

## Research Article

## Open Access

## Study: Role of FDG PET/CT imaging in follow up of Breast Cancer: Our Institutional Experience

Selma Agić-Bilalagić\*, Amela Begić, Miran Hadžiahmetović, Šejla Cerić, Amila Bašić and Ajla Arnautović-Halimić

Clinic for Nuclear Medicine and Endocrinology, Clinical Centre University of Sarajevo, Sarajevo, Bosnia and Herzegovina

### Article Info

**\*Corresponding author:**

**Selma Agić-Bilalagić**

Clinic for Nuclear Medicine and Endocrinology  
Clinical Centre University of Sarajevo  
Bolnička 25, 71000 Sarajevo  
Bosnia and Herzegovina  
E-mail: selmaagic@gmail.com  
selma.agic@ssst.edu.ba

**Received:** September 19, 2019

**Accepted:** October 14, 2019

**Published:** October 21, 2019

**Citation:** Agić-Bilalagić S, Begić A, Hadžiahmetović M, Cerić Š, Bašić A, Arnautović-Halimić A. Study: Role of FDG PET/CT imaging in follow up of Breast Cancer: Our Institutional Experience. *Madridge J Clin Res.* 2019; 3(1): 55-58.  
doi: 10.18689/mjcr-1000110

**Copyright:** © 2019 The Author(s). This work is licensed under a Creative Commons Attribution 4.0 International License, which permits unrestricted use, distribution, and reproduction in any medium, provided the original work is properly cited.

Published by Madridge Publishers

### Abstract

**Introduction:** Breast cancer is the most commonly occurring cancer in women and the second most common cancer overall. Early diagnosis of recurrent and metastatic disease in patients with breast cancer is of the highest importance in management of this disease.

**Objective:** To evaluate the role of FDG-PET/CT scan in follow up of breast cancer.

**Methods:** We studied 87 female patients with breast cancer that were referred for an FDG-PET/CT scan because of elevated tumor markers and negative or equivocal findings in conventional imaging studies. PET/CT images from January 2018 to March 2019 were respectively reviewed. All imaging was done at Clinic for Nuclear Medicine, Clinical Centre University of Sarajevo. All patients underwent a whole-body FDG-PET/CT scan in a combined PET/CT imaging.

**Results:** 58 of 87 patients had remote metastases diagnosed with PET/CT (66,6%), whereas 29 patients (33,3%) did not have any metastasis. 32 (36,8%) patients had bone metastases. 34 (39,1%) patients had metastasis in lymph nodes of the total number of patients, 27 (31,0%) had lung metastases and 18 (20,7%) had liver metastasis. 3 (3,4%) patients had spleen metastasis and 11 patients (12,6%) had recurrent disease.

**Conclusion:** The FDG-PET/CT scan plays an important role in follow up of breast cancer patients with a significant clinical impact on further management in these patients.

**Keywords:** FDG PET/CT; Breast cancer; Follow up.

### Introduction

Breast cancer is the most commonly occurring cancer in women and the second most common cancer overall. There were over 2 million new cases reported in 2018 [1]. It is the most common cancer in women in Europe with an estimated incidence of 562,500 in 2018 [2]. It is also the most common malignancy in women in the United States and is second only to lung cancer as a cause of cancer death [3].

In the Federation of Bosnia and Herzegovina, breast cancer is the third most common cause of cancer death overall with a share of 6.6% representing a decrease compared to 2016 when it was 7.0%. It is the most common cause of cancer death in women in Federation of Bosnia and Herzegovina. The number of new patients diagnosed with breast cancer in last year was 569 which represent 18.3% of new cases of all malignant diseases [4].

The overall management of breast cancer includes the treatment of local disease with surgery, radiation therapy, or both, and the treatment of systemic disease with cytotoxic chemotherapy, endocrine therapy, biologic therapy, or combinations of these [3].

Approximately 30% of breast cancer patients are likely to develop recurrence [5]. The presence of recurrent local and/or metastatic disease is generally associated with a poor prognosis [6]. Therefore it is of great importance to detect any local, regional or distant metastases as early and as accurately as possible to further better management of the disease and for therapy planning.

Conventional imaging modality like mammography, chest radiography, ultrasound (US), CT and MRI are usually the primary tools used in investigation of recurrent and/or metastatic disease. Although quite accurate, these imaging modalities do not always have the ability to precisely detect and localize recurrent disease mainly because they are not performed for the whole body, but rather for certain regions of the body. Therefore, it is difficult to evaluate the full extent of the disease. Also, modalities like CT and MRI define the nature of lesions, i.e., whether they are benign or malignant, based primarily on their size which can be a limiting factor for evaluating therapy response [7].

<sup>18</sup>F Fluorodeoxyglucose Positron-emission tomography (FDG PET) is a modality that demonstrates abnormal metabolic features associated with malignancy that often precede morphologic findings demonstrated with anatomic imaging [8]. It was found to be a sensitive modality in the assessment of breast cancer recurrence with a sensitivity ranging from 89% to 100% [9]. However, its specificity is often affected by the lack of anatomical localization and morphology. This is why hybrid imaging was introduced. Combined PET/CT systems are increasingly in use in nuclear medicine. In these systems, the PET images are fused with CT images and thus provide combined anatomic and metabolic imaging. The CT imaging is used to provide attenuation correction as well as better anatomic correlation for the PET imaging component. This modality allows more precise anatomic localization of PET abnormalities and in general has been shown to improve diagnostic accuracy compared with FDG PET alone [8].

Metastatic breast cancer is often responsive to systemic therapy, and although a cure is rarely achieved, with appropriate therapy, patients often have prolonged survival and preserved quality of life. FDG PET/CT can be particularly useful in this setting to evaluate the response of metastatic breast cancer to systemic therapy, since conventional imaging is often challenging in this setting.

The aim of this study was to evaluate the role of FDG-PET/CT scan in follow-up of breast cancer.

## Materials and Methods

In our study we evaluated 87 female patients with breast cancer that were referred for an FDG-PET/CT scan because of suspicion for recurrent disease, who had elevated tumor markers or negative or equivocal findings in conventional imaging studies. PET/CT images from January 2018 to March 2019 were reviewed. All imaging was done at Clinic for Nuclear Medicine, Clinical Centre University of Sarajevo. All patients underwent a whole-body FDG-PET/CT scan in a combined PET/CT imaging. Approval was obtained from the Ethical Committee of the Medical Faculty, University of Sarajevo. All patients provided written informed consent to participate in the study.

Imaging was done on PET/CT GE scanner. The protocol for the imaging was as following: Patients fasted for at least 6 h before receiving an intra-venous injection of 3 MBq/kg <sup>18</sup>F FDG (maximum of 370 MBq). Blood glucose level was measured before injection of the tracer, to ensure a level below 8.0 mmol/l. The imaging was done 60 minutes after the injection. First, the CT scan was performed using the following parameters: 120 mAs, 130 kV, 5 mm slice collimation. Then PET imaging was performed in 3-D mode with an acquisition time of 3 min per bed position (axial FOV16.2 cm). Images were acquired from the base of the skull to the mid-thigh level in the “arms-up” position. The CT acquisition was used for attenuation correction, fusion and for diagnosis.

The PET/CT imaging was analyzed quantitatively and qualitatively. Any area of increased FDG uptake was detected on PET/CT and each lesion was analyzed and characterized as benign, malignant or equivocal. A lesion with increased FDG uptake was characterized as benign when it was related to the physiologic uptake of FDG or to a known non-malignant process. Areas of increased FDG uptake greater than that of surrounding tissues, which could not be related to benign or physiologic FDG uptake or were localized in a suspicious mass on CT, were characterized as malignant. Any area of FDG uptake that could not be clearly characterized was diagnosed as equivocal (either malignant or benign). For quantitative analysis the maximum standardized uptake value (SUV) was measured at every site of FDG uptake. The diagnosis of malignancy was considered for every maximum SUV>2.5.

## Results

Out of 87 patients, the youngest patient was 32 years old, and the oldest was 82 years old. There was no correlation between the age of the patients and the incidence of the disease [ $\chi^2(87)=0.228, P>0.05$ ].

58 of 87 patients (66,6%) had pathological PET/CT studies, while 29 patients (33,3%) had absence of the disease or normal PET/CT studies (Figure 1). There was no correlation between the age of the patients and the incidence of the metastases of the disease [ $\chi^2(87)=0.818, P>0.05$ ].

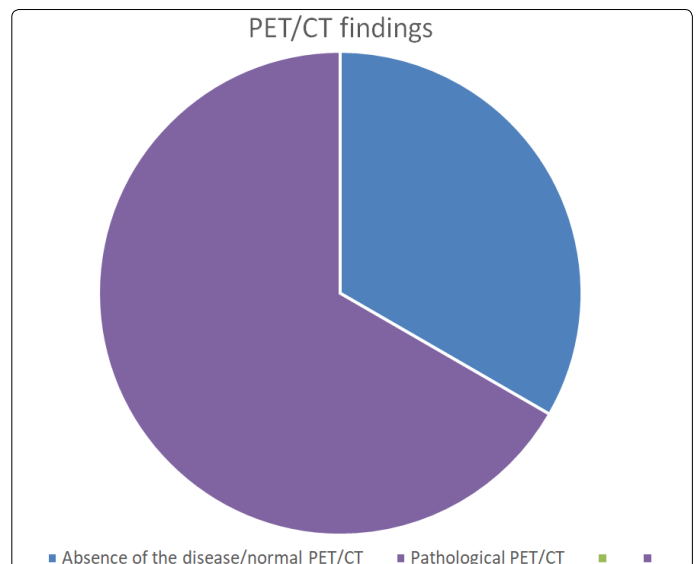

Figure 1. Results of PET/CT findings in 87 patients.

Among 58 pathological studies, 11 patients (n =11) had recurrent disease. There was no correlation between the age of the patients and the incidence of the recurrence of the disease [ $\chi^2(87)=0.992, P>0.05$ ].

34 (39,1%) patients had metastases in lymph nodes, and 32 (36,8%) patients had bone metastases (Figure 2). Lung metastases were detected in 27 patients (31,0%), whereas 18 patients (20,7%) had liver metastasis (Figure 3). Out of 48 patients with remote metastases, 3 patients (n=3) had spleen metastasis (Table 1).



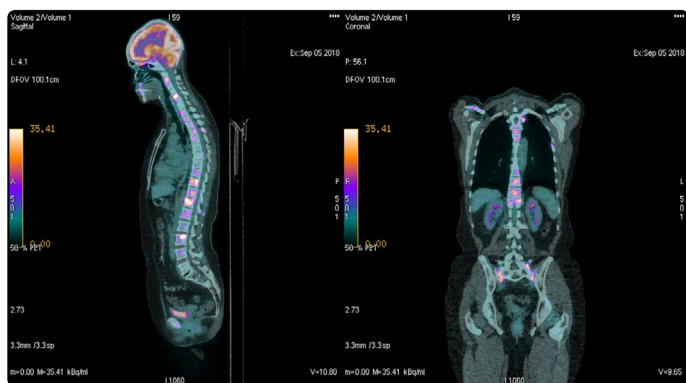

**Figure 2.** 53-year old patient with diagnosed breast cancer 11 years ago. The patient was referred for evaluation because of elevated tumor markers; PET/CT scans showed multiple bone metastases with pathological FDG uptake (SUVmax 18,4).



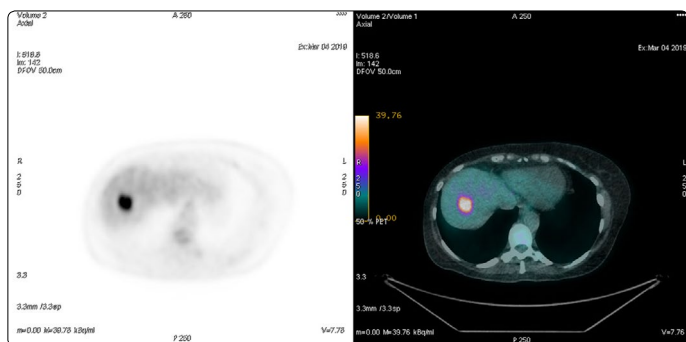

**Figure 3.** 48-year old patient with diagnosed breast cancer 3 years ago. The patient was referred for the evaluation because of a lesion in the liver that was detected on CT that had not changed in size over time. PET/CT scans showed high FDG uptake in the liver lesion (SUVmax 13,0).

**Table 1.** PET/CT findings in pathological PET/CT scans.

Region/metastases	No of patients
Lymph nodes	34
Bone	32
Lungs	27
Liver	18
Spleen	13

There was significant correlation between the age of the patients and lymph node metastases [ $\chi^2(87)=0.02, P<0.05$ ] and liver metastases [ $\chi^2(72)=0.04, P<0.05$ ]. For other metastases there was no significant correlation between the age of the patients and metastases.

3 patients had neck lymph nodes metastases (n=3), 5 patients had metastases in the lymph nodes of supra et infraclavicular region (n=5), 9 patients had metastases in axillar lymph nodes (n=9), 14 patients had metastases in the

lymph nodes in the mediastinum (n=14), 9 patients had metastases in hilar lymph, and 5 patients had metastases in the lymph nodes of the abdomen (n=5) (Table 2, Figure 4).

**Table 2.** Lymph node metastases by region.

Lymph node region	No of patients
Neck	3
Supra and infraclavicular	5
Axillar	9
Mediastinum	14
Hilar	9
Abdomen	5



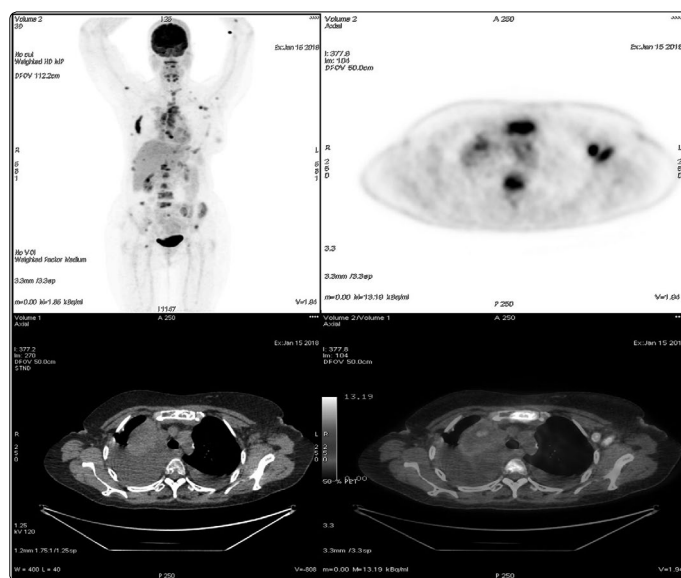

**Figure 4.** 54-year old patient with diagnosed breast cancer 5 years ago. The patient was referred for evaluation because of suspected recurrence; PET/CT scans showed multiple lymph node metastases (infraclavicular, left axillar, mediastinal et hilar), liver metastases, multiple bone metastases, and bilateral pleural effusion (SUVmax 22,1).

## Discussion

Early diagnosis of recurrent and metastatic disease in patients with breast cancer is of the highest importance in management of this disease. Detection of recurrent disease and distant metastases can affect the course of therapy and also enable insights into the effectiveness of the current therapy.

Therefore, it is of significant value to determine a diagnostic modality that is able to detect the full extent of the disease, including the number of sites and their localization.

The added value of FDG-PET/CT compared to other diagnostic modalities is mainly due the fact that a noninvasive whole body evaluation is possible in a single examination. It should be performed when there is strong suspicion of recurrent breast cancer disease.

In their study, Tatsumi et al. examined 69 patients; 61 of whom were examined because of suspected recurrence or for follow up. Out of 61 patients PET/CT accurately staged 52, the sensitivity, specificity and accuracy for the total population evaluated were 84%, 88%, 86%, respectively [9]. In this study among 58 pathological studies, 11 patients (11%) had recurrent disease.

In a large retrospective study, Manhor et al. investigated 111 patients with clinical suspicion of breast cancer recurrence or metastatic disease using PET/CT. They showed that PET/CT is a very sensitive and specific tool in detecting and restaging recurrent breast cancer. They reported sensitivity and specificity of 98.7%, 85.3%, respectively [10].

Aukema et al. demonstrated that PET/CT can detect distant metastases not visible on conventional imaging in patients with confirmed locoregional breast cancer recurrence. PET/CT was done for whole body staging in already diagnosed cases of recurrence in 5 patients to assess the extent of the disease. In 3 of 5 patients PET/CT revealed more metastatic sites in addition to those detected on conventional imaging modalities [11].

In this study we have shown that the PET/CT is useful in follow-up of patients with breast cancer. Indeed, the techniques accurately staged metastatic disease in 58 out of 87 patients. The majority of patients had lymph node and bone metastases, while there were also a significant number of patients with lung and liver metastases.

## Conclusion

Early diagnosis of recurrent and metastatic disease in patients with breast cancer is of the highest importance in management of this disease. The FDG-PET/CT scan plays an important role in follow up of breast cancer patients and in the detection of recurrent and metastatic disease. PET/CT has a significant clinical impact on further management in breast cancer patients.

## References

1. World Cancer Research Fund. Breast cancer statistics. American Institute of Cancer Research. 2018.
2. Ferlay J, Ervik M, Lam F, et al. Cancer Today (powered by GLOBOCAN 2018). Lyon, France: International Agency for Research on Cancer. 2018.
3. Gradishar WJ, Anderson BO, Balassanian R, et al. Invasive Breast Cancer Version 1, NCCN Clinical Practice Guidelines in Oncology. *J Natl Compr Canc Netw*. 2016; 14(3): 324-354. doi: 10.6004/jnccn.2016.0037
4. Institute of Public Health FB&H. Population health and healthcare in the Federation of Bosnia and Herzegovina. 2018.
5. Champion L, Brain E, Giraudet AL, et al. Breast cancer recurrence diagnosis suspected on tumour marker rising Value of whole-body 18-FDG-PET/CT imaging and impact on patient management. *Cancer*. 2011; 117(8): 1621-1629. doi: 10.1002/cncr.25727
6. Dirisamer A, Halpern BS, Flöry D, et al. Integrated contrast-enhanced diagnostic whole-body PET/CT as a first-line restaging modality in patients with suspected metastatic recurrence of breast cancer. *Eur J Radiol*. 2010; 73(2): 294-299. doi: 10.1016/j.ejrad.2008.10.031
7. Emad-Eldin S, Abdelaziz O, Harth M, Hussein M, Nour-Eldin NE, Vogl TJ. The clinical utility of FDG-PET/CT in follow up and restaging of breast cancer patients. *The Egyptian Journal of Radiology and Nuclear Medicine*. 2013; 44(4): 937-994. doi: 10.1016/j.ejnm.2013.07.0021
8. Rosen EL, Eubank WB, Mankoff DA. FDG PET, PET/CT, and Breast Cancer Imaging. *Radiographics*. 2007; 27: S215-S229. doi: 10.1148/rg.27si075517
9. Tatsumi M, Cohade M, Mourtzikos KA, Fishman EK, Wahl RL. Initial experience with FDG-PET/CT in the evaluation of breast cancer. *Eur J Nucl Med Mol Imag*. 2006; 33(3): 254-262. doi: 10.1007/s00259-005-1835-7
10. Manohar K, Mittal BR, Senthil R, Kashyap R, Bhattacharya A, Singh G. Clinical utility of F-18 FDG PET/CT in recurrent breast carcinoma. *Nucl Med Commun*. 2012; 33(6): 591-596. doi: 10.1097/MNM.0b013e3283516716
11. Aukema TS, Rutgers EJ, Vogel WV, et al. The role of FDG PET/CT in patients with locoregional breast cancer recurrence: a comparison to conventional imaging technique. *Eur J Surg Oncol*. 2010; 3(4): 387-392. doi: 10.1016/j.ejso.2009.11.009