

**Short Communication** 

**Open Access** 

# Dermoscopy of Kaposi's Sarcoma presenting as Longitudinal Erythronychia

Safae Zinoune1\*, Salim Gallouj1, Hanane Baybay1, Sara Elloudi1, Mounia Rimani2 and Fatima Zahra Mernissi1

<sup>1</sup>Department of Dermatology, University hospital Hassan II, Fez, Morocco <sup>2</sup>Hassan Center of Anatomopathology, Rabat, Morocco

## Article Info

\*Corresponding author: Safae Zinoune Doctor Department of Dermatology Hassan II University Hospital Fès, Morocco E-mail: dr.zinounesafae@gmail.com

Received: April 5, 2019 Accepted: April 16, 2019 Published: April 23, 2019

Citation: Zinoune S, Gallouj S, Baybay H, Elloudi S, Rimani M, Mernissi FZ. Dermoscopy of Kaposi's Sarcoma presenting as Longitudinal Erythronychia. Madridge J Case Rep Stud. 2019; 3(2): 146-147

doi: 10.18689/mjcrs-1000138

Copyright: © 2019 The Author(s). This work is licensed under a Creative Commons Attribution 4.0 International License, which permits unrestricted use, distribution, and reproduction in any medium, provided the original work is properly cited.

Published by Madridge Publishers

### Abstract

Madridge

Kaposi's sarcoma (KS) is a rare multifocal angioproliferative disorder of the vascular endothelium. Subungual localization of KS is very rare and under-diagnosed. In this article, we report the first description of the dermoscopic features of nail KS presenting as a longitudinal erythronychia. KS needs to be added into the differential diagnosis of longitudinal erythronychia of the nail unit.

Keywords: Dermoscopy; Kaposi; Sarcoma; Histology; Nail Diseases.

Journal of Case Reports and Studies

Kaposi's sarcoma (KS) is a multifocal, angioproliferative neoplasm that usually appears on the skin, but can also involve the visceral organs [1]. Subungual localization is very rare [2]. In this paper we report the first description of ungual KS presenting as longitudinal erythronychia.

A 78-year-old man presented with 2-years history of KS. Physical examination revealed erythematous-purplish larges plaques on both feet and hands, and an asymptomatic longitudinal erythronychia of the left big toe (Figure 1). Onychoscopy revealed a large longitudinal red-purplish band starting from the matrix with a degradation of it's color approaching the free edge of the nail (Figure 2. (A)) and an overflow of red color on the proximal fold simulating a "red micro Hutchinson sign" (Figure 2. (B)). We also noted the presence of fine filiform hemorrhages and distal onycholysis. A general examination showed no other abnormality.

The differential diagnosis included, ungual Bowen's disease, onychopapilloma, glomus tumor, subungual amelanotic melanoma and subungual KS. No bony lesions were identified on radiographic studies. A transungual punch biopsy of the matrix after partial proximal nail avulsion was performed. Intraoperative noncontact dermoscopy revealed a purple mal-limited tumor on the matrix and allowed to guide our biopsy (Figure 3).

The histological examination of the nail matrix revealed a spindle cells proliferation forming irregular slits with some inflammatory infiltrates (Figure 4, (A)) and iron deposit after Perl's staining (Figure 4, (B)). Immunohistochemical examination revealed a positive expression to the non-specific endothelial marker CD34 and to antibodies to HHV-8 (Human Herpes Virus 8) latent nuclear antigens (Figure 4, (C) and (D)). These findings were consistent with Kaposi sarcoma.

KS is a rare multicentric angioproliferative disorder of endothelial origin that usually occurs in patients with immunodeficiency [1]. The subungual location of KS presenting as a longitudinal erythronychia has not been reported in the literature and our case seems to be the first.

The presence of a red-purplish longitudinal band at onychoscopy is in favor of a matrix localization, more precisely in proximal matrix given the interruption of lunula

#### Madridge Journal of Case Reports and Studies

and the absence of interval between the emergence of the band and the proximal ungual fold. The overflow of the purple color on the proximal fold can be explained by an invasion of the surrounding structures. This aspect is similar to the micro-Hutchinson sign of melanoma.

The differential diagnosis of this subungual form of Kaposi's disease include all diseases presenting as a longitudinal erythronichia like onychopapilloma, ungual Bowen's disease, glomus tumor of the matrix, subungual verrucous dyskeratoma and subungual amelanotic melanoma. Only histology can confirm the diagnosis and eliminates a Bowen's disease, particularly in elderly patients.

Subungual KS is an under-diagnosed location. To the best of our knowledge, this is the first description of the dermoscopic features of nail Kaposi's disease presenting as a longitudinal erythronychia. The combination of red-purplish band and red micro-Hutchinson sign. It might be a useful clue to include KS into the differential diagnosis of longitudinal erythronychia.

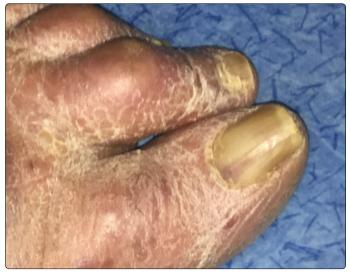

Figure 1. Longitudinal erythronychia of the first left big toe with erythematous-purplish cutaneous plaques.

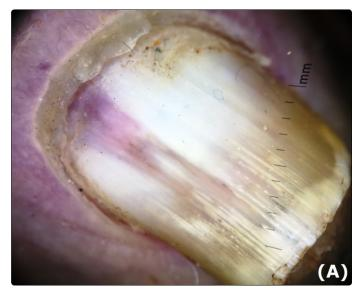

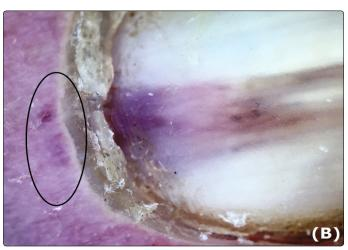

Figure 2. Nail Kaposi's disease dermoscopic features: (A): Longitudinal red-purplish band starting from the matrix with a degradation of the color approaching the free edge of the nail. (B): purplish spot on the proximal fold simulating a "red micro Hutchinson sign" (circle).

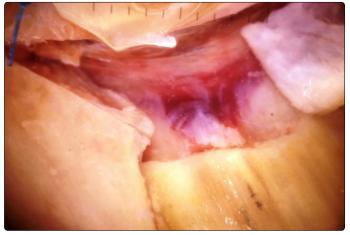

Figure 3. Intra-opérative dermoscopy showing a purplish homogenous area.

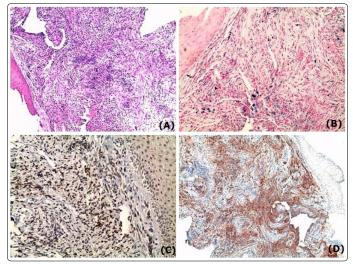

Figure 4. Kaposi disease, histologic findings: (A): Spindle cells proliferation forming irregular slits with some inflammatory infiltrates. (B): Perl's positive staining. (C): CD34 positive expression. (D): HHV8 positive nuclear expression.

### References

- Curtiss P, Strazzulla LC, Friedman-Kien AE. An Update on Kaposi's Sarcoma: Epidemiology, Pathogenesis and Treatment. *Dermatol Ther (Heidelb)*. 2016; 6(4): 465-470. doi: 10.1007/s13555-016-0152-3
- Lee DY, Park SW. Kaposi sarcoma mimicking pyogenic granuloma below the toenail. Int J Dermatol. 2014; 53(3): e202-e204. doi: 10.1111/j.1365-4632.2012.05770.x